

Meninges Layers



Cerebral Meningeal Layers
Spinal Meningeal Layers

Cerebral meninges



Dura mater :

Internal layer
External layer

Arachnoid membrane
Pia mater



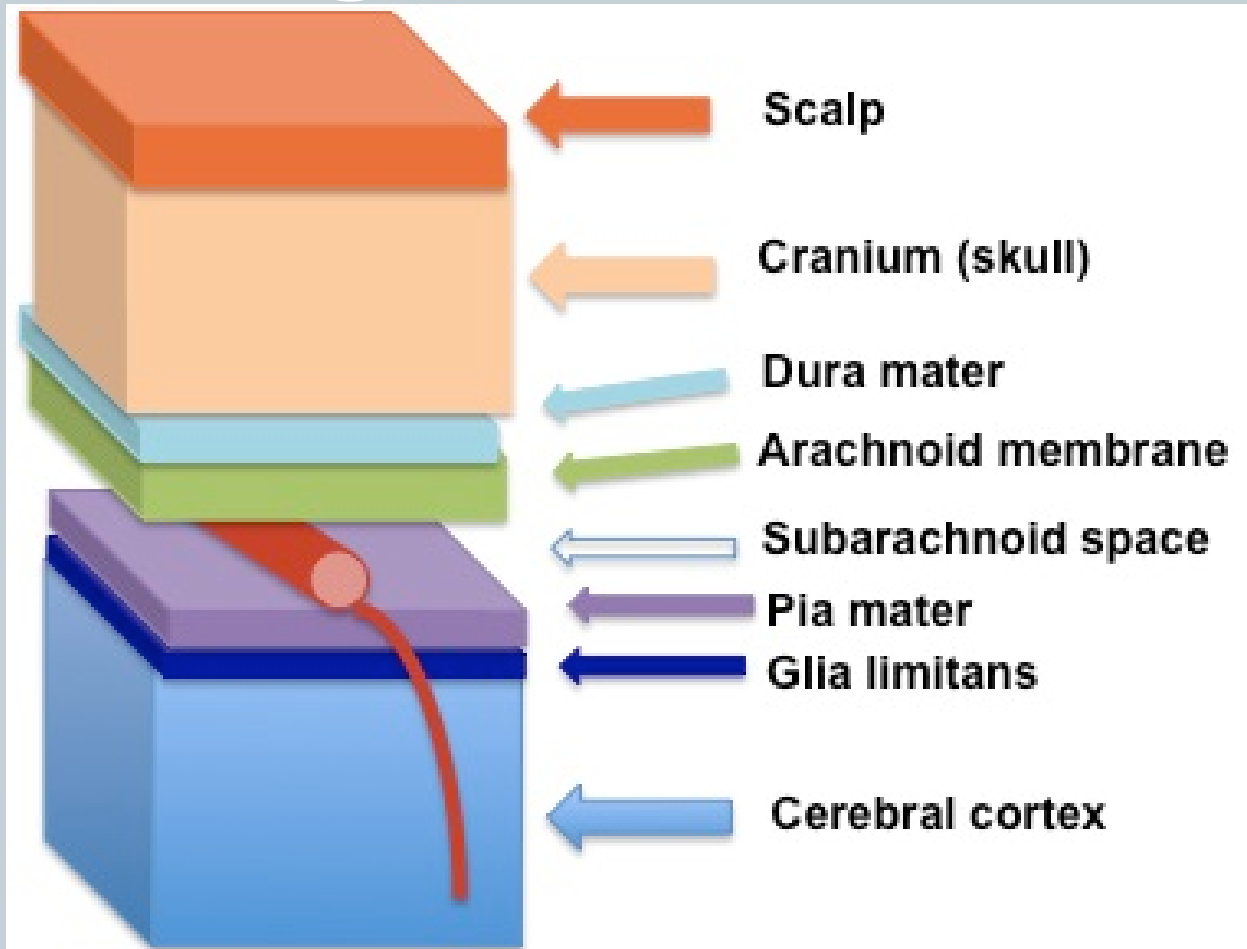

Cerebral meninges



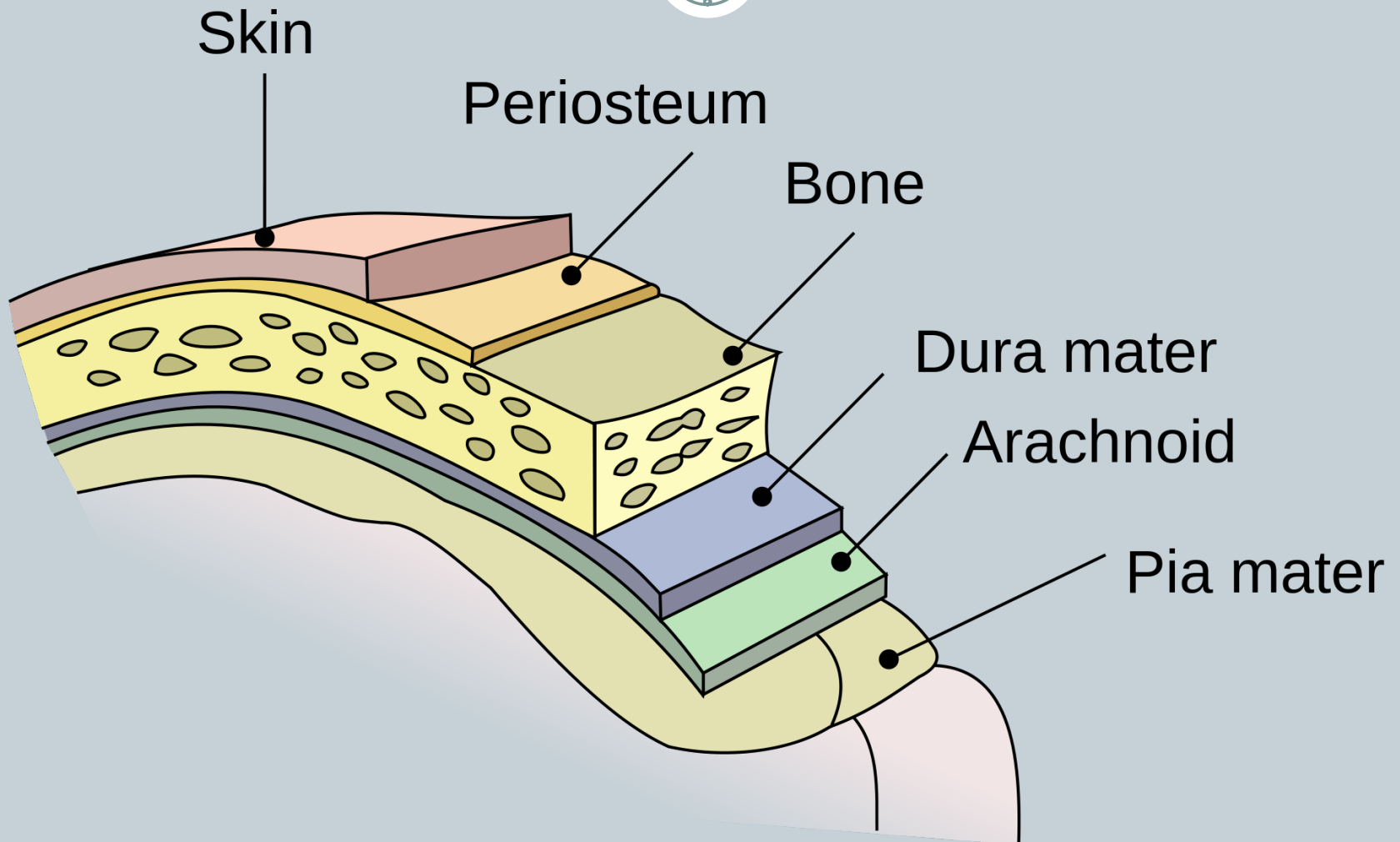

Dura mater :

Internal layer

External layer



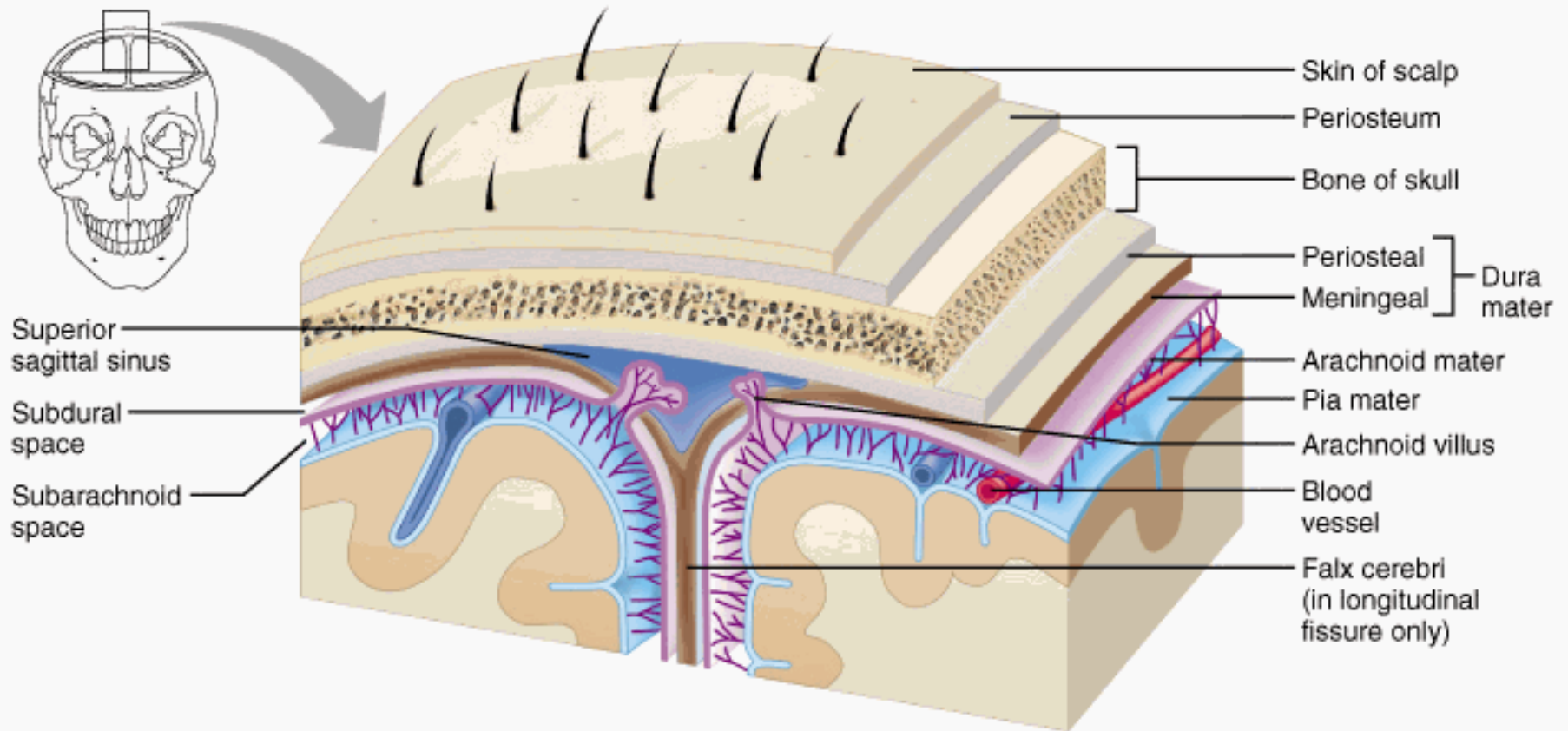

(a)

Dura mater



Dural Venous Sinuses Cerebral Septums :

- *Falx Cerebri*
- Tentorium Cerebelli
- Falx Cerebelli
- Diaphragma Sellae

Dural sinuses



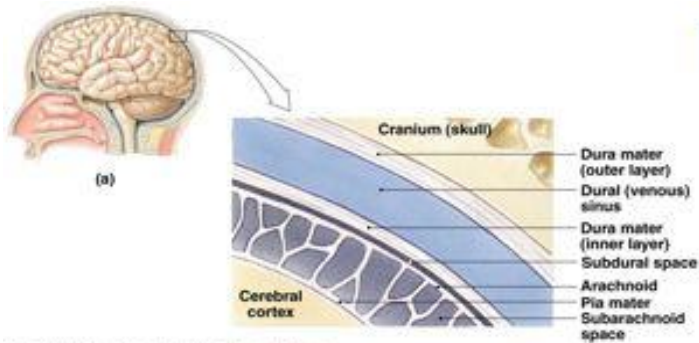

Copyright © 2007 Pearson Education, Inc., publishing as Benjamin Cummings



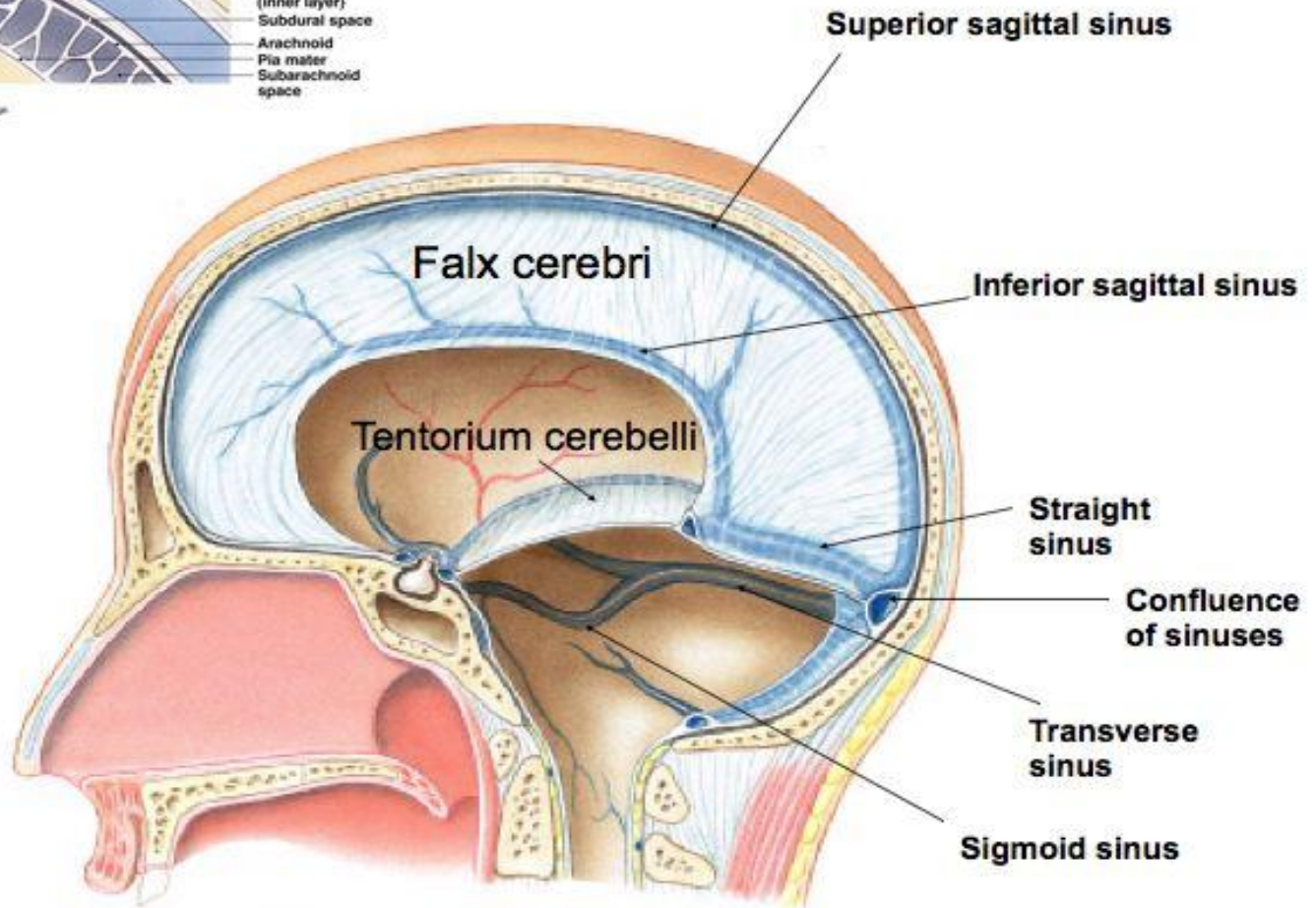

(b)

Dura mater



Dural Venous Sinuses Cerebral Septums :

- Falx Cerebri
- *Tntorium Cerebelli*
- Falx Cerebelli
- Diaphragma Sellae





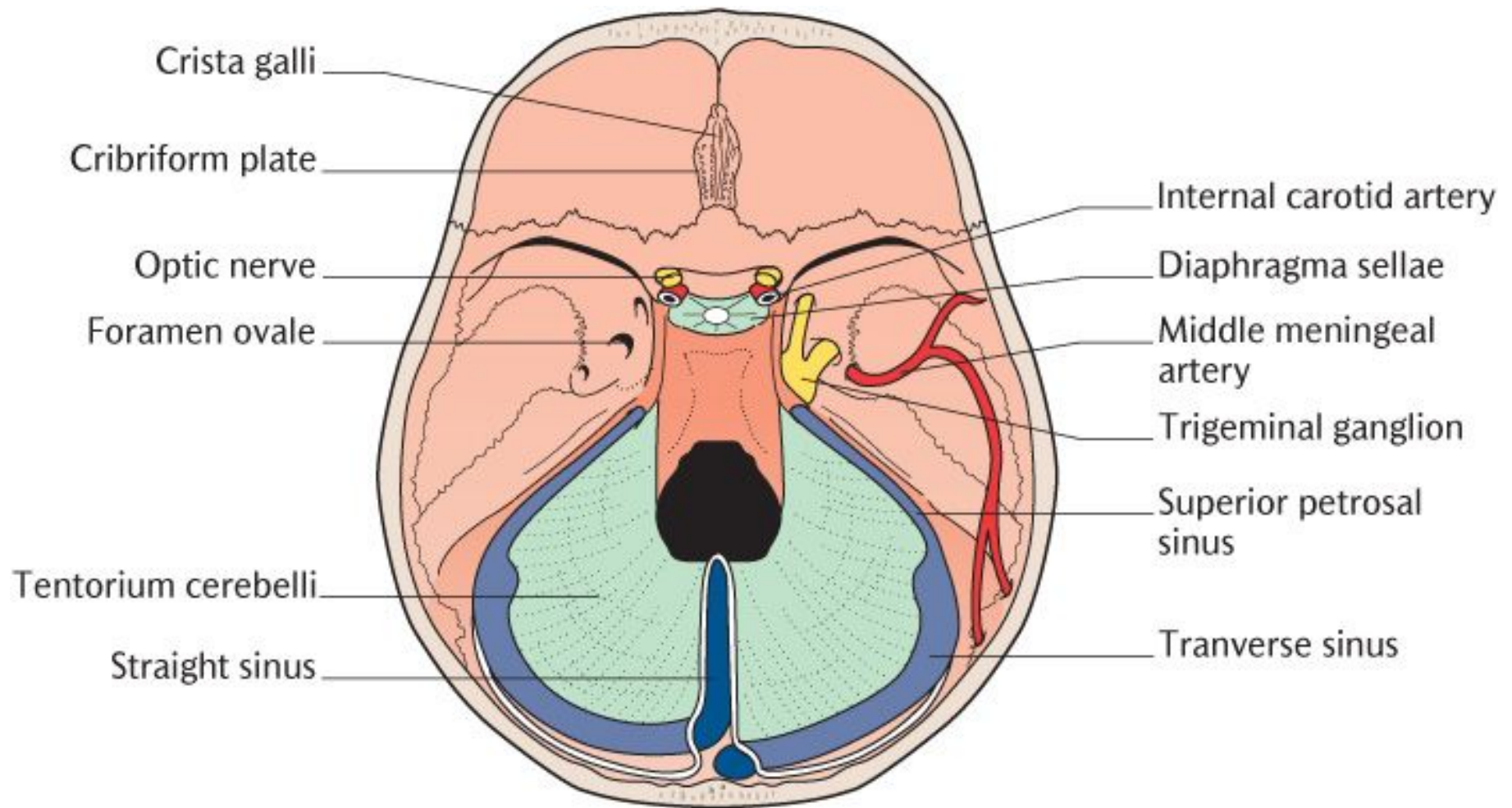

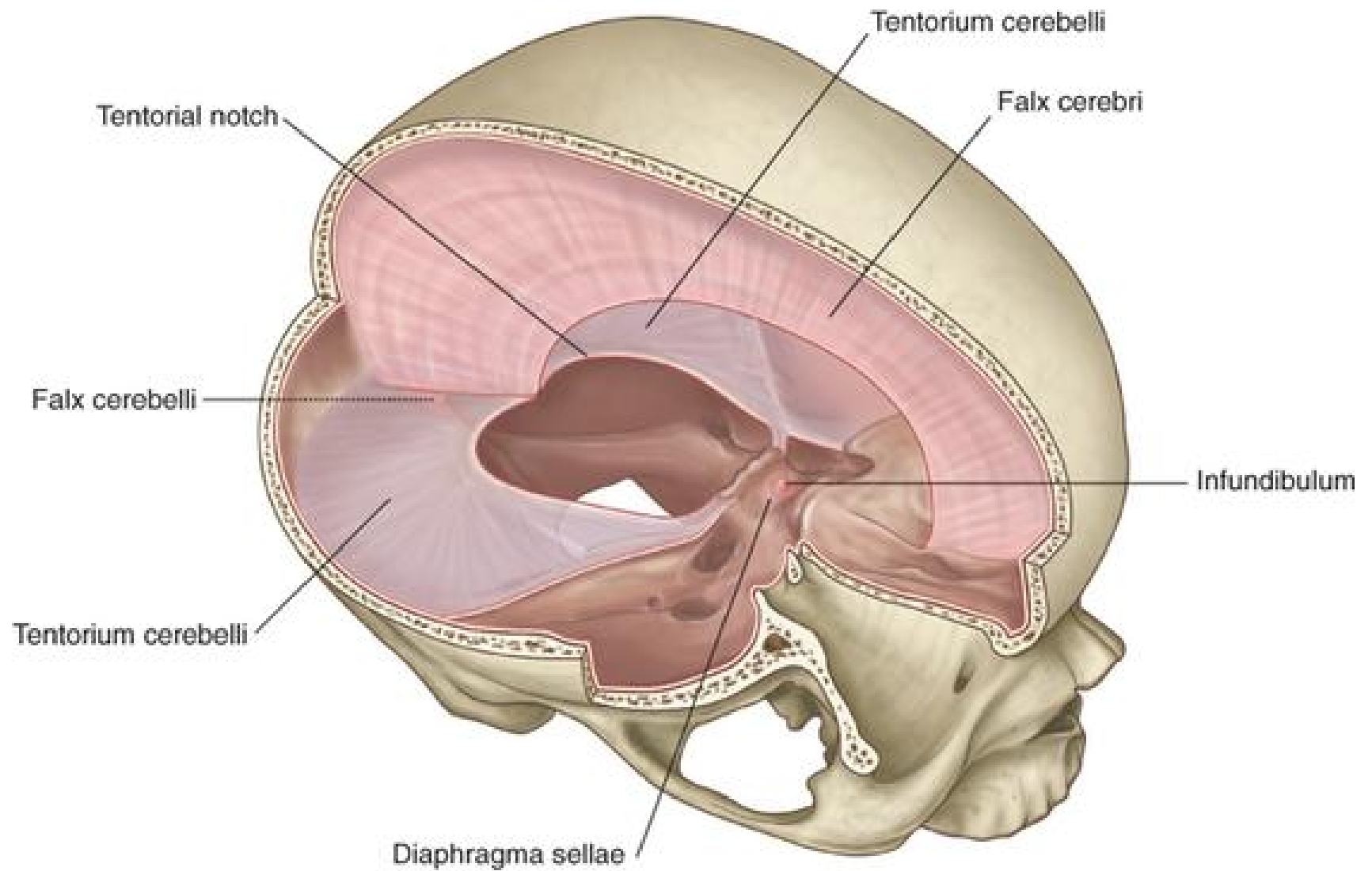

Drake: Gray's Anatomy for Students, 2nd Edition.

Copyright © 2009 by Churchill Livingstone, an imprint of Elsevier, Inc. All rights reserved.

Dura mater



Dural Venous Sinuses Cerebral Septums :

- Falx Cerebri
- Tentorium Cerebelli
- *Falx Cerebelli*
- Diaphragma Sellae

Copyright © The McGraw-Hill Companies, Inc. Permission required for reproduction or display.



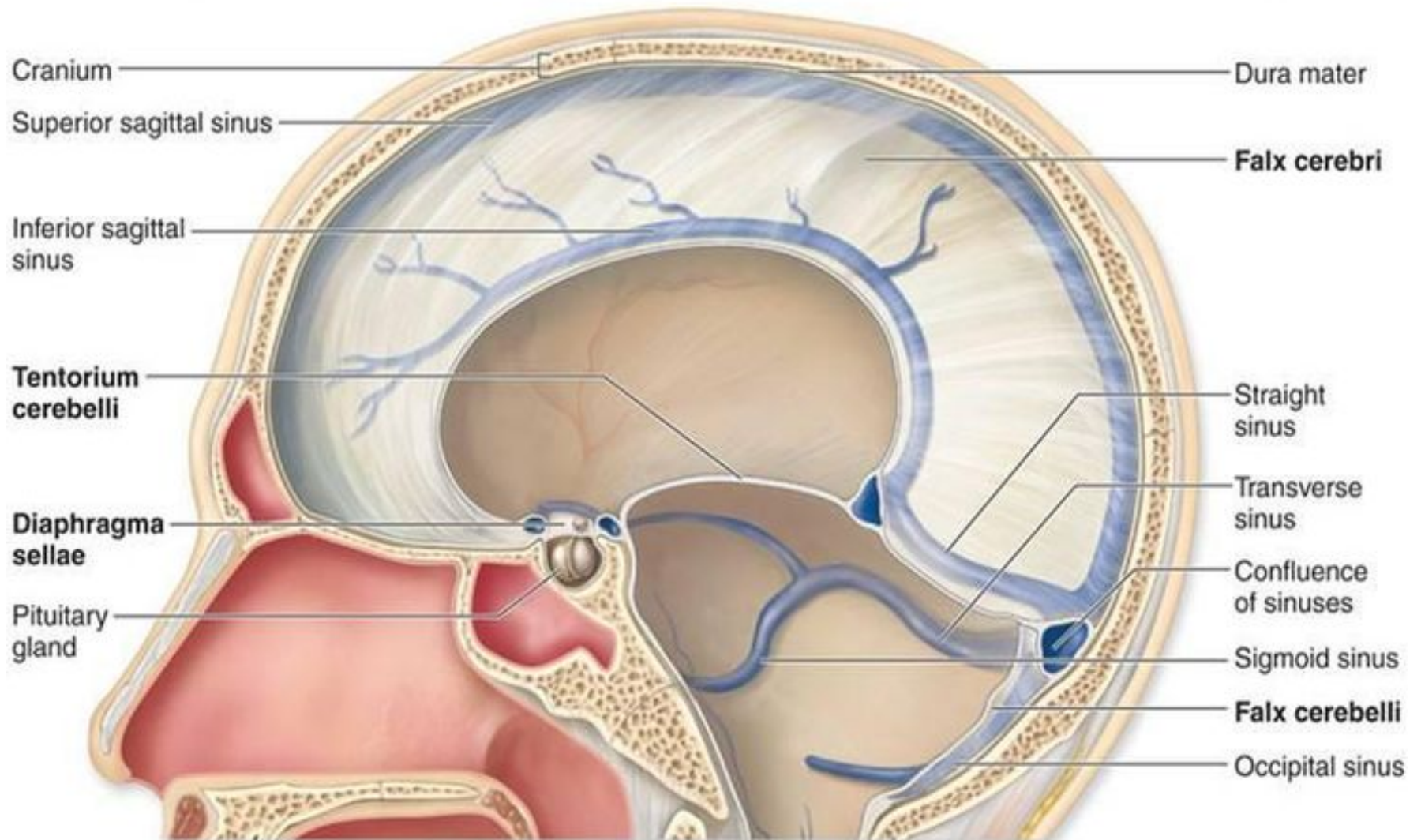

Dura mater



Dural Venous Sinuses Cerebral Septums :

- Falx Cerebri
- Tentorium Cerebelli
- Falx Cerebelli
- *Diaphragma Sellae*

Anatomy of the hypothalamus and pituitary



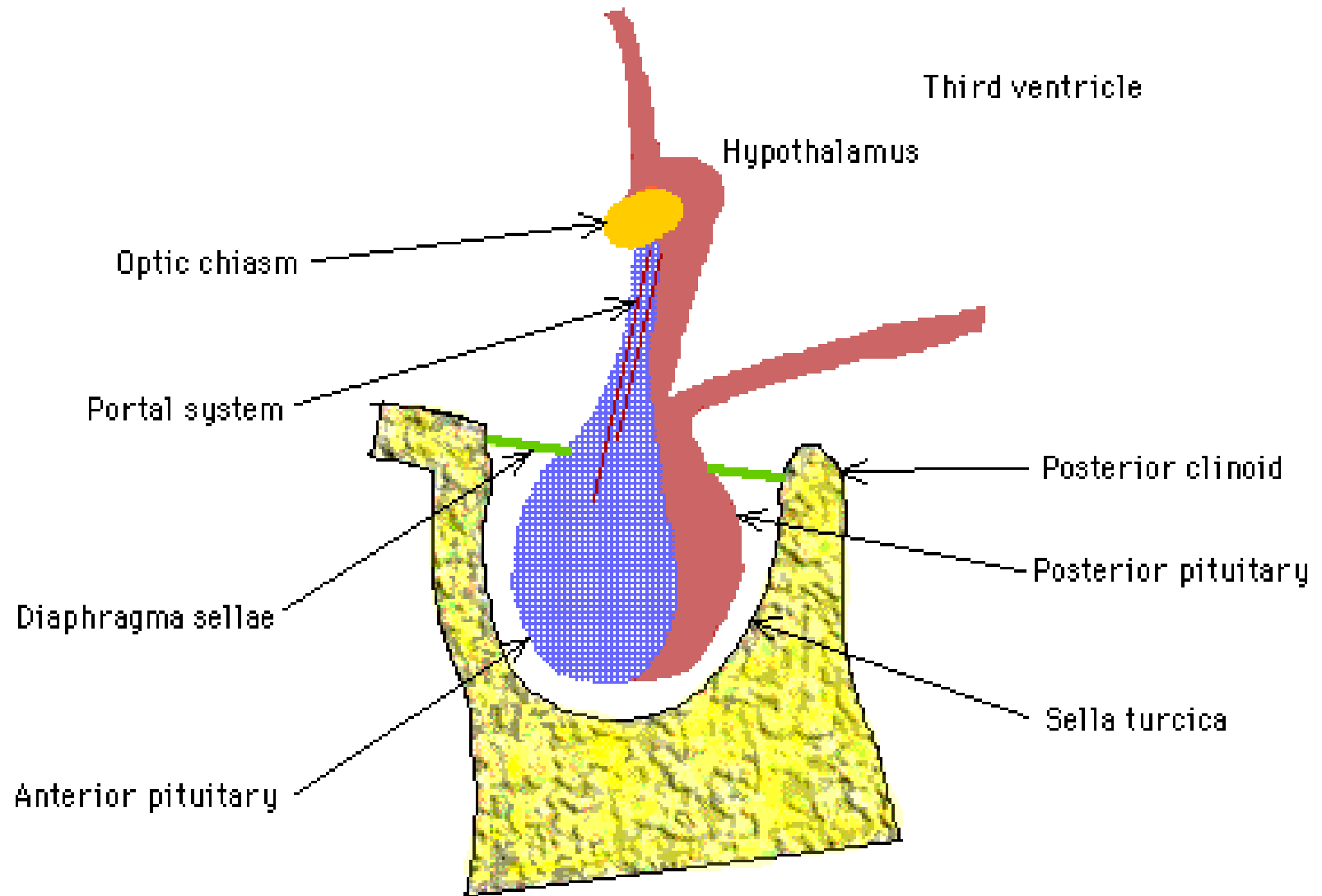

Dura mater

Arachnoid membrane

Pia mater



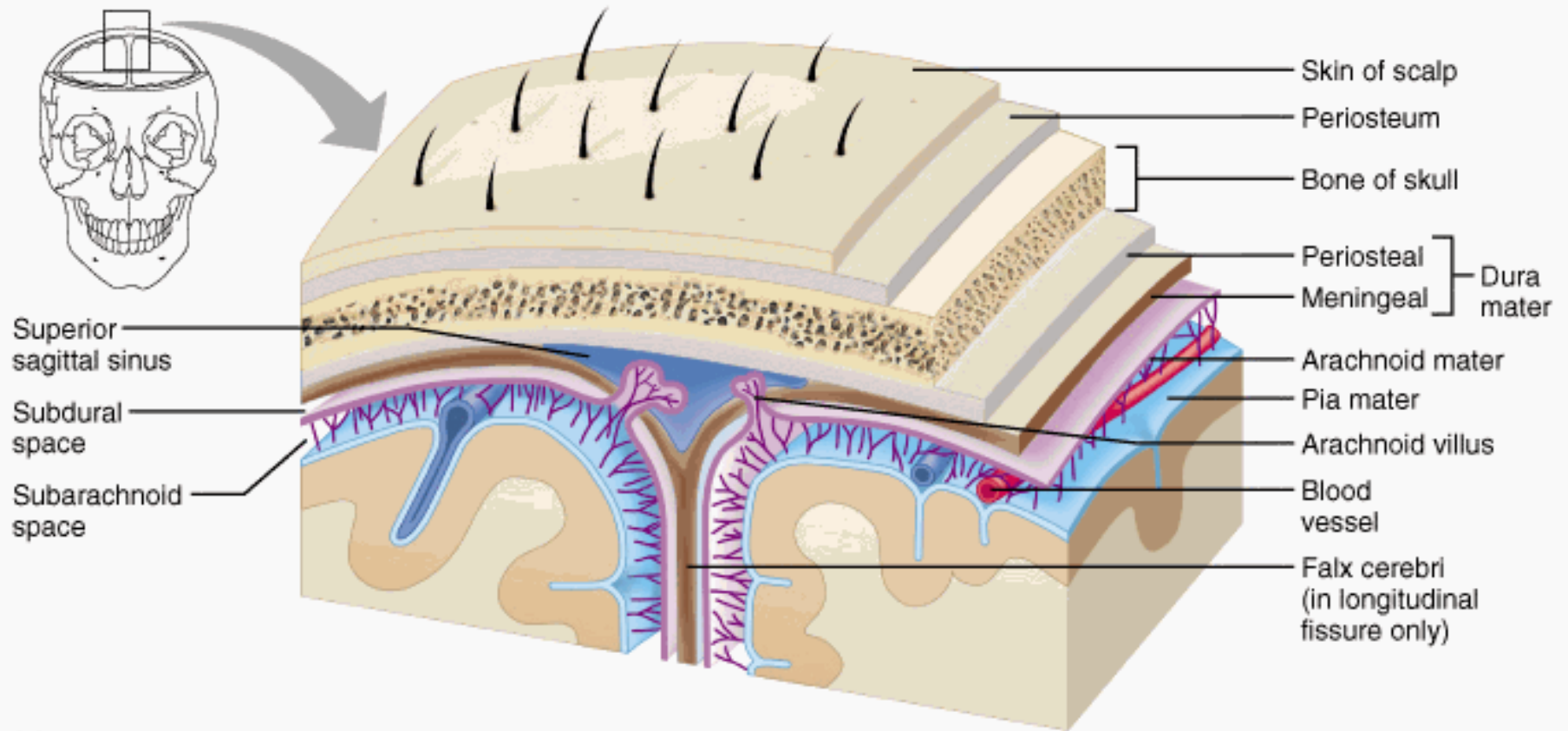

(a)

Copyright © 2001 Benjamin Cummings, an imprint of Addison Wesley Longman, Inc.

Dura mater

Arachnoid membrane

Pia mater

